

Asian Journal of Case Reports in Surgery

Volume 7, Issue 2, Page 464-468, 2024; Article no.AJCRS.124754

Ossification of a Post-traumatic Low Frontal Subcutaneous Hematoma Treated Via Trans-eyebrow Approach: A Clinical Case

FONDOP Joseph ^a, PUEPIE Marlene ^b, MOUMI Mirelle ^c,
HAMAN N.O. ^d, DIKONGUE DIKONGUE A ^a,
DJAM CHEFOR Alain ^{a*}, MOTAH Mathieu ^e
and DJIENTCHEU Vincent de Paul ^d

a FMSB Université de Dschang, Cameroon.
 b Hopital Régional de Bertoua, Cameroon.
 c Hopital Géneral de Douala, Cameroon.
 d Hopital Général de Yaoundé, Université de Yaoundé 1, Cameroon.
 e Université de Bertoua, Cameroon.

Authors' contributions

This work was carried out in collaboration among all authors. All authors read and approved the final manuscript.

Article Information

Open Peer Review History:

This journal follows the Advanced Open Peer Review policy. Identity of the Reviewers, Editor(s) and additional Reviewers, peer review comments, different versions of the manuscript, comments of the editors, etc are available here: https://www.sdiarticle5.com/review-history/124754

Case Report

Received: 12/08/2024 Accepted: 14/10/2024 Published: 19/10/2024

*Corresponding author: E-mail: djamalain@gmail.com;

ABSTRACT

Background: Post-traumatic hematomas can be subcutaneous or subperiosteal, with the latter being rare outside the neonatal period. These hematomas typically resorb spontaneously but can occasionally ossify. Ossification is extremely rare and may occur in the context of carcinosis.

Case Presentation: We report a case of a 13-year-old child who sustained a head injury in November 2022. The injury occurred when the child was accidentally struck on the head by a neighbor while watching a football match. The initial symptoms included a painful swelling in the right periorbital region, rated 8/10 on the visual analogue scale, with no loss of consciousness. The pain resolved within two weeks without treatment, but the swelling persisted and progressively increased in size. Six months later, the swelling was treated with warm water massage and local ointments. Due to the persistence of the mass, the patient was referred to neurosurgery. Examination revealed a hard, bony swelling in the right fronto-naso-orbital region. A CT scan showed a calcified formation measuring 20x36x41 mm, confirmed after surgery by trans eyebrow approach.

Discussion: Post-traumatic orbitofrontonasal swellings result from lesions of the vessels, either subcutaneous, muscular, or subperiosteal, likely with an associated hematoma. These hematomas generally evolve towards resorption. However, in rare cases, unresorbed hematomas may calcify after 11 months. This phenomenon is often associated with subperiosteal hematomas. The case presented highlights the rare progression of a subperiosteal hematoma to ossification, emphasizing the need for careful monitoring and timely intervention.

Conclusion: This underscores the importance of monitoring case hematomas for potential complications such as calcification. even in pediatric patients. Early recognition and appropriate management are crucial to prevent long-term sequelae.

Keywords: Post-traumatic hematomas; subcutaneous hematomas; ossification; head injury.

1. INTRODUCTION

A hematic post-traumatic skin swelling, following fine puncture-aspiration, may be subcutaneous or subperiosteal. A post-traumatic subcutaneous hematoma is an accumulation of blood between the skin and the periosteum. It generally evolves towards spontaneous resorption, with ossification being extremely rare and potentially occurring in the context of carcinosis. A subperiosteal hematoma is the accumulation of blood between the periosteum (perioranium) and the bone. It can occur during the neonatal period but is rare at other ages. It can be self-absorbed in most cases and can sometimes cause ossification. We report a case of post-traumatic low frontal swelling of the right periorbital region, which progressed to ossification when operated on via the transorbital approach.

2. CLINICAL CASE

A 13-year-old child was the victim of an accidental blow in November 2022. He was hit on the head by his neighbor while

watching a football match on television. The painful swelling was assessed at 8/10 on the visual analogue scale. There was no initial loss of consciousness. The disappeared completely without treatment two weeks later, but a progressive increase in the size of the tumor was The noted. tumor was treated with water local warm massage and ointments six months later due to the persistent The patient was then referred to neurosurgery. Examination revealed a hard, bony the frontoswelling in right naso-orbital region. A CT scan revealed a calcified formation measuring 20x36x41 mm in the right frontal sinus, suggestive of an osteoma (Figs. 2 and 3). Surgical excision of the mass by bilateral transapproach 4) allowed evebrow (Fig. removal of a calcified bone mass about 5 cm in diameter (Fig. 5) with good postoperative followup, no infection, and good healing (Fig. 6). The pathological anatomy examination reveals that it is a bone mass without any notion of malignancy.

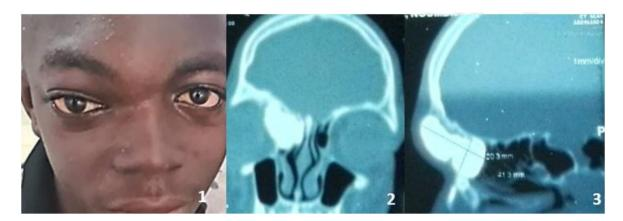

Fig. 1. Fronto-orbito-nasal swelling
Figs. 2 and 3. Craniofacial CT scan in bone window showing calcification

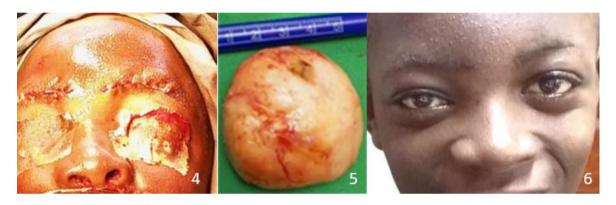

Fig. 4. bilateral trans eyebrow incision, Fig. 5. frontonasal osteoma extracted, Fig. 6. postoperative scarring

3. DISCUSSION

Post-traumatic orbitofrontonasal swellings result from lesions of the vessels, either subcutaneous. muscular, or subperiosteal, probably with an associated hematoma. The evolution of this hematoma is generally towards resorption [1]. After 11 months, unresorbed post-traumatic hematomas may calcify. It is found in calcinosis, and only subperiosteal hematomas have been described, evolving exceptionally ossification. These hematomas mainly affect the skull, the maxillofacial region, the orbit, and the iliac wing [2-7]. They occur in children and young adults and are mainly due to closed trauma; they are acute lesions occurring in the aftermath of direct, violent trauma [8-10]. A calcified hematoma can still be absorbed slowly and often disappears over 3 to 6 months. Exceptionally, post-traumatic hematomas evolving aneurysmal bone cysts have been described in hematomas under the iliac periosteum.

The hematoma described in our patient evolved towards ossification. Osteogenesis is probably due to the combined action of certain factors active in the blood and a certain tension of the hematoma on the local periosteum. Osteogenic progenitor cells in the periosteum, cytokines, and growth factors in the hematoma play a role in the ossification process, similar to events occurring at the healing fracture site. The occurrence of ossification of the hematoma suggests that the periosteum of a 13-year-old adolescent has great potential for osteogenesis. This suggests that a subperiosteal hematoma that has not been absorbed after 1 month should be treated rapidly to avoid ossification. The potential for periosteal osteogenesis is great, which may give a new idea to cranioplasty.

Ossification of the hematoma in the orbitofrontonasal region creates an unsightly swelling on the face, especially when it is lateralized, as in the case of our patient [11].

Once ossification has occurred, the hematoma must be treated surgically. (2). Two surgical approaches are indicated: the bicoronal incision, which is more invasive, especially when the hair implantation is high, and the trans-eyebrow incision, which is minimally invasive and more aesthetic, as the scars are covered by the eyebrows. Given the size of the swelling, we opted for the bilateral trans-eyebrow approach. Intraoperatively, an ossified mass of almost 5 cm3 was found, attached to the joint between the nasal spine of the frontal bone and the clean bone of the nose, confirming the subperiosteal origin of the initial hematoma. Assessment of the incision two years later appeared discreet and unnoticed.

4. CONCLUSION

A trivial trauma can lead to hemorrhagic swelling, creating a hematoma. This hematoma can evolve, independently of its size, towards ossification, which can be treated surgically. The surgical treatment is aesthetic, with the scar completely covered by the eyebrows.

DISCLAIMER (ARTIFICIAL INTELLIGENCE)

Author(s) hereby declare that NO generative Al technologies such as Large Language Models (ChatGPT, COPILOT, etc) and text-to-image generators have been used during writing or editing of this manuscript.

CONSENT

As per international standards, parental written consent has been collected and preserved by the author(s).

ETHICAL APPROVAL

As per international standards or university standards written ethical approval has been collected and preserved by the author(s).

COMPETING INTERESTS

Authors have declared that no competing interests exist.

REFERENCES

1. Bienvenu B. Treatment of subcutaneous carcinomatosis of connective tissue diseases. The Journal of Internal Medicine; 2014. 06/20/14.

- DOI: 10.1016/i.revmed.2014.04.018.
- Wang, Yong MD, Zhang Jiliang BS. Ossification of subperiosteal haematoma, The potential of periosteal osteogenesis in cranioplasty, ARTICLES P3. Ooriginals Journal of Craniofacial Surgery. 2013, September;24(5):1603-1605.
 - DOI: 10.1097/SCS.0b013e3182a20ffb;
- 3. Peter Hughes, David Dow, Lucinda Boyer, Vicki Morganti; Chronic ossifying subperiosteal haematoma of the iliac bone, J Med Imaging Radiat Oncol. 2019, August;63(4):479-480.
- 4. Mbaye M, Ndiaye Sy ELC, Cisse Y, Barry LF, Thiam AB, Thioub M, Ndoye N, Ba MC, Badiane SB. Infant ossified cephalohaematoma: A case report and review of the literature Infant ossified cephalohaematoma: A case report. Health Sci. Dis. 2020, June;21(6):101-103. Available:www.hsd-fmsb.org
- Chida K, Kubo N, Suzuki T, et al. Surgical treatment of ossified cephalhematoma: A case report. No Shinkei Geka. 2008; 36:529-533.
- Wang Yong, Zhang Jiliang. Ossification of subperiosteal haematoma, the potential of periosteal osteogenesis in cranioplasty, Original articles. Journal ofcraniofacial surgery. 2013, september;24(5):1603-05. DOI 10.1097/SCS. 0b013e3182a20ffb
- 7. Peter Hughes, David Dow, Lucinda Boyer, Vicki Morganti. Chronic ossifying subperiosteal haematoma of the iliac bone, Medical imaging-Case of the month. Journal of Medical Imaging and Radiation Oncology. 2019, 14 March 2019;63(4):479-480.
 - Available:https://doi.org/10.1111/1754-9485.12869
- 8. Unay a, Coffin Sa, Chatellier Ab, Arion Ac. Lux Ossification of a post-traumatic subperiosteal orbital hematoma: Case report. Journal Français d'Ophtalmologie. 2019, November;42(9):e423-e425.
- Ben J Zakoun, Dallaudière B, Palazzo E, Lefere M, Monteil J, Dieudé P. A chronic ossified subperiosteal haematoma of the iliac wing. Journal of Diagnostic and Interventional Radiology. 2014;879-81.
 - Available:http://dx.doi.org/10.1016/j.jradio. 2014.02.003
- Guillin R, Moser T, Koob M, Khoury V, Chapuis M, Ropars M, et al. Subperiosteal hematoma of the iliac bone: imaging features of acute and chronic stages with

emphasis on pathophysiology. Skeletal Radiol. 2012;41(6):667-75.

11. Rosenberg AE, in Kumar V, Abbas AK, Fausto N (eds), Robbins and

Cotran's. Bone, joints and soft tissue tumors. Pathological Basis of Disease, ed 7. Elsevier Saunders. 2005;1288.

Disclaimer/Publisher's Note: The statements, opinions and data contained in all publications are solely those of the individual author(s) and contributor(s) and not of the publisher and/or the editor(s). This publisher and/or the editor(s) disclaim responsibility for any injury to people or property resulting from any ideas, methods, instructions or products referred to in the content.

© Copyright (2024): Author(s). The licensee is the journal publisher. This is an Open Access article distributed under the terms of the Creative Commons Attribution License (http://creativecommons.org/licenses/by/4.0), which permits unrestricted use, distribution, and reproduction in any medium, provided the original work is properly cited.

Peer-review history:

The peer review history for this paper can be accessed here: https://www.sdiarticle5.com/review-history/124754